SHORT COMMUNICATION

∂ OPEN ACCESS

Taylor & Francis Group

Routledge

Role of preliminary registry data in development of a clinical trial for an innovative device: a small but integral piece of a health policy initiative

Donald R. Ricci^{a,b}, Joost de Vries^c and Raphael Blanc^d

^aDivision of Cardiology, University of British Columbia, Vancouver, B.C., Canada; ^bEvasc Medical Systems Corporation, Vancouver, B.C., Canada; ^cDepartment of Neurosurgery, Radboud University Nijmegen, Nijmegen, Netherlands; ^dAssistant Chief of Interventional Radiology, Ophthalmological Foundation A. de Rothschild, Paris, France

ABSTRACT

Establishing a national health policy at a macro level involves the integration of a series of health initiatives across a spectrum of activities, including clinical care. Evaluation of the safety and efficacy of a new medical device ultimately evolves to testing in humans. The pathway to a formal prospective clinical trial includes a stepwise appreciation of pre-clinical data and detailed analysis of data obtained from preliminary registries, where information about appropriate patient selection and use of the device is obtained. Evaluation of procedural and follow-up efficacy and safety data in a preliminary series of cases, chosen to simulate published data, allows the design and conduct of clinical trials that are required to verify preliminary observations, closing the loop on one aspect of modifying health policy decisions.

ARTICLE HISTORY

Received 13 December 2016 Revised 15 December 2016 Accepted 20 December 2016

KEYWORDS

Clinical trial; intracranial bifurcation aneurysm; health policy; registry data; medical device

Introduction

Establishing a national health policy at a macro level involves the integration of a series of health initiatives across a spectrum of activities, including clinical care. The World Health Organization's statement is that 'outcomes can be improved through increased and more focused investment in monitoring and evaluating how national health policies, strategies, and plans are implemented ... when properly designed, this allows for learning, continuous improvement of the planning process and timely corrective measures. It also contributes to documenting policy reform processes.'[1] One of these activities is the conduct of a clinical trial designed to determine utility of a new drug or device in the management schema of a disease entity.

Evaluation of the safety and efficacy of a new medical device begins with intensive pre-clinical ('bench' and animal) testing but must, at some stage, evolve to testing in humans who suffer from the disease entity that the device was designed to treat. This should occur cautiously and deliberately by highly experienced and skillful clinicians familiar with the disease entity, the device, the clinical milieu and the conduct of clinical trials. The purpose of this brief communication is to describe the rationale used to initiate a formal prospective clinical trial of an innovative device, eCLIPs (eVasc Neurovascular Enterprises ULC, eVasc Medical Systems Corp, Vancouver, Canada), using data from an ad hoc registry developed for the purpose. The approach to training for the use of new medical devices has already been described.[2]

Study perspective

The eCLIPs Device is a self-expanding nitinol non-circumferential device with anchor and leaf segments (Figure 1), the latter bridging the neck and allowing for coil retention, flow diversion, a platform for endothelial growth so that the aneurysm closes permanently by thrombosis and cicatrization, and allowing the device to be incorporated into the vessel wall.

It was designed to embody features that met specific unmet needs in management of intracranial bifurcation aneurysms, particularly those with a wide neck, an especially complex type of anatomy (i.e. the basilar artery or carotid terminus) that have had a variety of off-label treatment approaches that have not resulted in consistently good long term outcomes. The features of the eCLIPs system include: device removable, retractable and repositionable before detachment; non-shortening on deployment; absence of device migration; stable platform during coil delivery; coil retention; flow disruption away from the aneurysm; platform for endothelial growth; no compromise of access to side branches and good wall apposition accruing to its non-circumferential design. Pre-

CONTACT Donald R. Ricci 🖾 ricci@mail.ubc.ca 💽 Vancouver, B.C., Canada

© 2017 The Author(s). Published by Informa UK Limited, trading as Taylor & Francis Group.

This is an Open Access article distributed under the terms of the Creative Commons Attribution License (http://creativecommons.org/licenses/by/4.0/), which permits unrestricted use, distribution, and reproduction in any medium, provided the original work is properly cited.

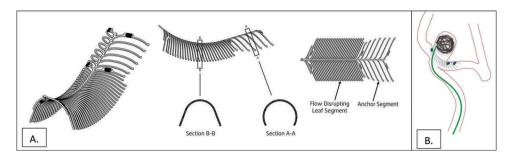

Figure 1. (a). Illustration of eCLIPs device in 3-D (left), side (middle) and plan (right) views. (b). Illustration of eCLIPs device deployed with anchor segment in sidebranch and leaf portion bridging the neck, behind which are coils delivered by catheter penetrating ribs of leaf portion.

clinical clinical assessment of the eCLIPs device in a rabbit model of bifurcation aneurysms shows adherence to these features required for definitive and sustained aneurysm exclusion from the circulation and incorporation of the device into the vessel wall to produce a physiologic remodeling of the aneurysm.[3]

Un-ruptured or stabilized ruptured aneurysms at the bifurcation of the basilar artery or carotid terminus are a rare anatomic subset of bifurcation intracranial aneurysms. Currently no standard of care is available to manage this type of aneurysm. Current options for the endovascular treatment of bifurcation aneurysms include (i) simple coiling (no stent) and balloon remodeling; (ii) the use of commercially available stents 'offlabel' to create a Y- or T-stent in conjunction with coils; (iii) coil retaining devices; and (iv) intrasaccular devices. However, all these techniques have limitations.

Simple coiling of bifurcation aneurysms is associated with significantly higher aneurysm recurrence rates compared to sidewall aneurysms: a recurrence rate of 35% at an average follow-up of 30 months,[4] a large proportion of which was due to coil compaction.[5]

Stent assisted coiling using a variety of stents and various techniques has not improved on the aneurysm recurrence rate at between 18% and 37%.[6–10]

Y-stent assisted coiling, first proposed by Chow et al in 2004,[11] is performed in Y-shaped bifurcations by placing two stents in the parent artery with each stent in one of the bifurcation branches, creating a new bifurcation point across the neck of the aneurysm.[11] However, placing two stents in this manner is a compromise that does not allow either stent to bridge the aneurysm neck at its midportion because of a necessary triangular gap that exists (Figure 2); it leaves more metal in the arterial system permanently to serve as a source for thrombi or emboli, impedes access to side branches and perforators, and doubles the cost compared with placing one stent in optimal position.[12] Small series have confirmed the feasibility of the procedure, but associated with high risk. Bartolini et al. [13] suggested that Y and X stent-assisted

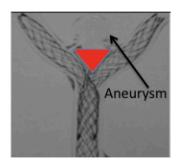

Figure 2. Illustration of dual Y-stenting in bifurcation aneurysm glass model, showing triangular gap between stents and neck of aneurysm.

coiling was associated with a high rate of complications, 10% procedure-related permanent morbidity, and 1% mortality rate. Outcome data for coil retaining devices are sparse and indicate in various time periods of follow-up an important rate of aneurysm recurrence or persistence. [14–18] Intrasaccular devices are gaining in popularity, but these also show a significant rate of aneurysm recurrence or persistence.[14,19-23] The primary reason for the universal and apparently consistent rate of recurrence at the site of a bifurcation is speculated to be the unimpeded water hammer effect, or the jet effect of blood flow, from the main vessel into the aneurysm,[24,25] resulting in coil compaction. Coil retaining devices do not mitigate the water hammer effect. Compaction of intrasaccular devices is also apparent.[22] The features designed into the eCLIPs device, particularly the neck bridging and its attendant attributes, may reduce or obliterate this effect.

Methodology

Initial eCLIPs implants took place in 2013 under Health Canada's Special Access Program. This program 'permits health care professionals to access custom-made and unlicensed medical devices for emergency use or when conventional therapies have failed, are unavailable or are unsuitable to provide a diagnosis, treatment or prevention for patients under their care.'[26] The intent of these

implants was to obtain 'first in human' experience in a patient population that had no other therapeutic option and, at the discretion of their treating physicians, had a reasonable chance of clinical benefit from the eCLIPs device. Experience using the eCLIPs device also came from European implants after granting of CE Mark status in 2014. Each case, and its follow-up, was reviewed by a multidisciplinary team. This combined early experience, comprising a registry covering 13 international centers, allowed the operators to learn the nuances of device implantation - the 'learning curve'[2] and identify anatomic variants that are particularly suited, and those that are not, to eCLIPs usage. Critical to this process is collection of acute procedural and follow-up safety and outcome data in all patients. These earliest results have been reported [27] and contain the entirety of the experience in the first 33 patients, including patients who would not gualify under CE Mark granted Indications for Use ('treatment of intracranial aneurysms arising from bifurcation branch artery diameters in the range of 2.0 mm-3.25 mm') or FDA Humanitarian Use Designation criteria ('intracranial saccular aneurysm with a diameter of >5 mm arising at the internal carotid artery bifurcation or the basilar artery bifurcation, with a bifurcation branch artery diameter in the range of 2.0 mm-3.25 mm'). In order to obtain data that would allow at least an approximate comparison with published outcomes, it is important to analyze results in patients who meet certain inclusion and exclusion criteria. These results may then define a cohort that may be the subject of a formal prospective clinical trial.

Results

Efficacy

Figure 3 shows a flow chart of the entire clinical activity to 31 May 2016, and includes data already published (to September 2015).[27]

As of May 2016, 43 patients were considered for eCLIPs implantation at a bifurcation, the majority at

basilar and carotid termini. The eCLIPs Device was successfully deployed in 79% of patients considered for eCLIPs treatment (34/43). The reasons for nondeployment - the nine abandoned cases - included a change in or a difference in interpretation of the anatomy from the screening CTA to digital angiography at the time of the procedure, and caution in application of a new device in challenging anatomic situations ('learning curve' issues). Of the 34 implants, two of the patients did not meet inclusion criteria (giant aneurysms) and two with very wide and broad necks had a strategy of 'neck narrowing' rather than full bridging of the neck with the eCLIPs device. Therefore, 30 patients met criteria that ordinarily would be included in a clinical trial of bifurcation aneurysms, and comparative to most of the published literature for this anatomic subset. Of these, 18 reached at least a six-month time period after the index procedure and available for imaging and clinical follow-up. One of these died of an unrelated traumatic event,¹ eight months after the procedure but before follow-up imaging could be completed, leaving 17 patients, presented in Figure 4.

From the Index procedure to follow-up, no patient had a regression in Raymond Score.[28]

Shown more analytically in Figure 5, at the time of the procedure, 12% (N = 2/17) of patients had achieved complete aneurysm occlusion (Raymond 1), 41% (N = 7/17) had partial occlusion (Raymond 2), and 47% (N = 8/17) had persistent aneurysms (Raymond 3), indicating loose coiling. At the 6–9-month follow-up, no patient had a persistent aneurysm (Raymond 3) (N = 0 /17), and all had either Raymond 1 score (41%) or Raymond 2 score (59%).

Safety

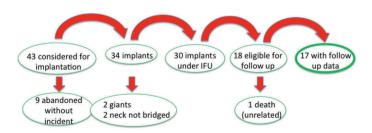

Complications in the entire cohort of 43 patients are shown in Table 1.[27]

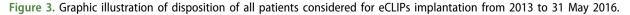

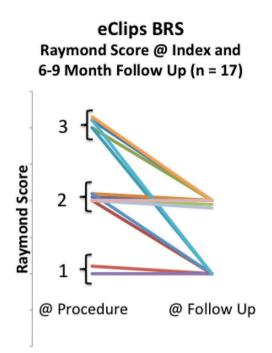

 Table 1. Complications documented in all patients considered for implantation of eCLIPs device.

Complication	Number of patients	Comment
Death ²	3	2 giant ³ ;[27] 1 guide wire perforation ⁴
Stroke	1	Guide wire perforation ⁵
Transient ischemic attack	2	Transient cortical blindness; transient aphasia

Table 2. Procedural adverse events documented in all patients considered for implantation of eCLIPs device.

Adverse events	Number of patients	Comment
Dissection	1	Asymptomatic ⁶
Vasospasm	4	Asymptomatic; resolved with catheter removal and administration of vasodilating agent ⁷
Thrombotic event	2	Asymptomatic ⁸

week after the eCLIPs procedure requiring re-treatment with six nano-coils.[27]

Figure 4. Raymond scores at index procedure and at follow-up in all patients reaching at least six-month anniversary after eCLIPs implantation.



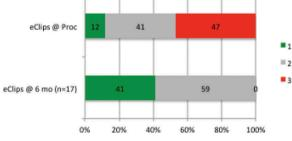

Figure 5. Percentage of patients allocated to Raymond scores 1–3 at index procedure and at follow-up.

In eCLIPS implanted patients, two (N = 2/34) adverse events (Table 2) occurred after the eCLIPS procedure. There was one instance of residual at the neck region which was recoiled three months later. There was another instance where a patient had symptoms of subarachnoid hemorrhage (SAH) one

Discussion

This continued improvement of Raymond Score from procedure to follow-up in patients treated with eCLIPs as seen in Figure 3 is unique compared to current methods used to treat bifurcation aneur-

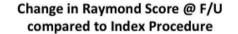

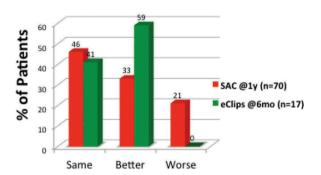

Figure 6. Comparative follow-up data versus Index procedure (eCLIPs vs. stent assisted coiling, SAC).

²No deaths occurred at the time of eCLIPs procedure

³Late rupture and mass effect; death at 10 and four months, respectively (Canada)

⁴Hemorrhage over the pericallosal region, with mass effect inferiorly; subsequent review of case images suggested that the bleeding was likely due to distal wire perforation during first branch access (UK).

⁵Distal to the target site (i.e. not device related); amongst the group in whom no eCLIPs device was implanted.

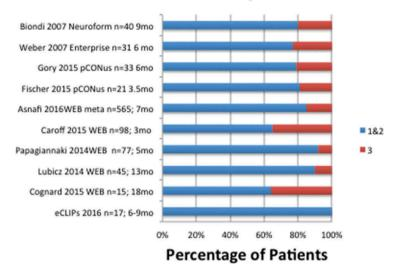

Raymond Score at f/u: Rx for IC wide-neck bifurcation aneurysms

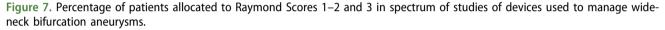

ysms, most notably stent assisted coiling (SAC), as illustrated in Figure 6.

Typically, SAC is associated with regression in at least 20% of cases from procedure to follow up.[7]

The efficacy results of the preliminary eCLIPs registry of patients meeting inclusion criteria for management of wide-neck bifurcation aneurysms, though numbers are small, show superior results to preliminary results from clinical trials with similar inclusion criteria for alternative management options for bifurcation aneurysms, illustrated in Figure 7. While no eCLIPs patient had a Raymond 3 score at follow-up, patients treated with a variety of devices reportedly have 20–37% Raymond 3 at follow-up.

In other words, across the gamut of devices used to manage this complex anatomic subset, dual stenting, coil-retaining devices, and intrasaccular devices, persistent or recurrent aneurysms (Raymond Score 3) are common at follow-up.

The safety profile is analogous to that reported for similar trials.

eCLIPs in patients with bifurcations aneurysms, particularly at the basilar and carotid termini. In this population, these data highlight successful access to the target vasculature and deployment of eCLIPs device with an acceptable safety profile. The registry suggests an unprecedented long-term improvement to the patient outcome of treating bifurcation intracranial aneurysms with a favorable aneurysmal occlusion rate and no evidence of recurrence or persistence at six months follow-up.

These results are favorable enough to justify a formal prospective clinical trial for verification.

A thoughtful and transparent analysis of preliminary registry data can identify a patient cohort with similar characteristics as exists in published reports, as justification for developing a formal prospective clinical trial whose outcome should be integral to furthering clinical care policies and treatment paradigms, particularly in rare and complex conditions.

Conclusion

The preliminary efficacy results from the on-going registry support the potential clinical benefit of

Disclosure statement

No potential conflict of interest was reported by the author. Dr. Ricci is a principal of eVasc Medical Systems. Dr. De Vries is

⁶Caused by initial 4 F French diagnostic catheterization catheter (not eCLIPs catheters) requiring stenting.

⁷Two of these were related to placement of the eCLIPs microcatheter, a common occurrence with catheter-based treatments in the cerebral vasculature, and in one case resulted in the decision not to deploy the device.

⁸One secondary to antiplatelet therapy resistance, resolving spontaneously with removal of the device; second involved platelet aggregation of thrombus after eCLIPs deployment requiring microcatheter targeted abciximab administration.

principal investigator of eVasc's European clinical trial and consultant to eVasc Medical Systems.

References

- Organization WH. National health policies, strategies, and plans. 2016; [cited 2016]. Available from: http:// www.who.int/nationalpolicies/processes/evaluation/ en/.
- [2] Ricci DR, Marotta TR, Riina HA, et al. A training paradigm to enhance performance and safe use of an innovative neuroendovascular device. J Market Access Health Policy. 2016;4:1–6.
- [3] Marotta TM, Riina HA, McDougall I, et al. M. K. Physiologic Remodeling of Bifurcation Aneurysm: pre-clinical results of the eCLIPs device. J Neurosurg. Forthcoming.
- [4] Jin SC, Kwon OK, Oh CW, et al. Simple coiling using single or multiple catheters without balloons or stents in middle cerebral artery bifurcation aneurysms. Neuroradiology. 2013;55(3):321–326.
- [5] Henkes H, Fischer S, Mariushi W, et al. Angiographic and clinical results in 316 coil-treated basilar artery bifurcation aneurysms. J Neurosurg. 2005;103(6):990–999.
- [6] Piotin M, Blanc R. Balloons and stents in the endovascular treatment of cerebral aneurysms: vascular anatomy remodeled. Front Neurol. 2014;5:41.
- [7] Hetts SW, Turk A, English JD, et al. Stent-assisted coiling versus coiling alone in unruptured intracranial aneurysms in the matrix and platinum science trial: safety, efficacy, and mid-term outcomes. AJNR Am J Neuroradiol. 2014;35(4):698–705.
- [8] Biondi A, Janardhan V, Katz JM, et al. Neuroform stentassisted coil embolization of wide-neck intracranial aneurysms: strategies in stent deployment and midterm follow-up. Neurosurgery. 2007;611:460–469. discussion 8-9.
- [9] Weber W, Bendszus M, Kis B, et al. A new self-expanding nitinol stent (Enterprise) for the treatment of wide-necked intracranial aneurysms: initial clinical and angiographic results in 31 aneurysms. Neuroradiology. 2007;49(7):555– 561.
- [10] Chalouhi N, Jabbour P, Gonzalez LF, et al. Safety and efficacy of endovascular treatment of basilar tip aneurysms by coiling with and without stent assistance: a review of 235 cases. Neurosurgery. 2012;71 (4):785–794.
- [11] Chow MM, Woo HH, Masaryk TJ, et al. A novel endovascular treatment of a wide-necked basilar apex aneurysm by using a Y-configuration, double-stent technique. AJNR Am J Neuroradiol. 2004;25(3):509–512.
- [12] Cross DT 3rd, Moran CJ, Derdeyn CP, et al. Neuroform stent deployment for treatment of a basilar tip aneurysm via a posterior communicating artery route. AJNR Am J Neuroradiol. 2005;26(10):2578–2581.
- [13] Bartolini B, Blanc R, Pistocchi S, et al. "Y" and "X" stent-assisted coiling of complex and wide-neck intracranial bifurcation aneurysms. AJNR Am J Neuroradiol. 2014;35(11):2153–2158.

- [14] Fischer S, Weber A, Titschert A, et al. Single-center experience in the endovascular treatment of wide-necked intracranial aneurysms with a bridging intra-/extra-aneurysm implant (pCONus). J Neurointerv Surg. 2016;8(11):1186–1191.
- [15] Gory B, Aguilar-Pérez M, Pomero E, et al. pCONus device for the endovascular treatment of wide-neck middle cerebral artery aneurysms. AJNR Am J Neuroradiol. 2015;36 (9):1735–1740.
- [16] Lubicz B, Morais R, Alghamdi F, et al. The pCONus device for the endovascular treatment of wide neck bifurcation aneurysms. J Neurointerv Surg. 2016;8 (9):940–944.
- [17] Gory B, Spiotta AM, Mangiafico S, et al. PulseRider stentassisted coiling of wide-neck bifurcation aneurysms: periprocedural results in an international series. AJNR Am J Neuroradiol. 2016;37(1):130–135.
- [18] Spiotta AM, Chaudry MI, Turk AS, et al. Initial experience with the PulseRider for the treatment of bifurcation aneurysms: report of first three cases in the USA. J Neurointerv Surg. 2016;8(2):186–189.
- [19] Armoiry X, Turjman F, Hartmann DJ, et al. Endovascular treatment of intracranial aneurysms with the WEB device: a systematic review of clinical outcomes. AJNR Am J Neuroradiol. 2016;37(5):868–872.
- [20] Asnafi S, Rouchaud A, Pierot L, et al. Efficacy and safety of the woven endobridge (WEB) device for the treatment of intracranial aneurysms: a systematic review and meta-analysis. AJNR Am J Neuroradiol. 2016;37:2287– 2292.
- [21] Caroff J, Mihalea C, Klisch J, et al. Single-layer WEBs: intrasaccular flow disrupters for aneurysm treatment feasibility results from a European study. Am J Neuroradiol. 2015;36(10):1942–1946.
- [22] Cognard C, Januel AC. Remnants and recurrences after the use of the WEB intrasaccular device in large-neck bifurcation aneurysms. Neurosurgery. 2015;765:522–530. discussion 30.
- [23] Colla R, Cirillo L, Princiotta C, et al. Treatment of wideneck basilar tip aneurysms using the web II device. Neuroradiol. 2013;26:669–677.
- [24] Damşa T, Appel E, Cristidis V. "Blood-hammer" phenomenon in cerebral hemodynamics. Math Biosci. 1976;29(3– 4):193–202.
- [25] Kwan ES, Heilman CB, Shucart WA, et al. Enlargement of basilar artery aneurysms following balloon occlusion– "water-hammer effect". Report of two cases. J Neurosurg. 1991;75(6):963–968.
- [26] The medical devices special access programme: special access programme device evaluation division, medical devices bureau, therapeutic products directorate, health Canada; Available from: http://www.hc-sc. gc.ca/dhp-mps/acces/md-im/sapmdfs_pasimfd-eng. php.
- [27] Chiu AH, De Vries J, O'Kelly C, et al. The second generation eCLIPs endovascular clip system: initial experience. J Neurosurg. Forthcoming.
- [28] Roy D, Milot G, Raymond J. Endovascular treatment of unruptured aneurysms. Stroke. 2001;32:1998–2004.